



SEM TRAINERS & SYSTEMS

WHERE TIME MOVES AHEAD TO KEEP PACE WITH KNOWLEDGE

SEM- Scientific Educative Methods in Science, Engineering & Medicine

Mobile : +91 88495 63724
Mobile 1: +91 98791 03905

Email: sem@semtrainers.com
Website: www.semtrainers.com



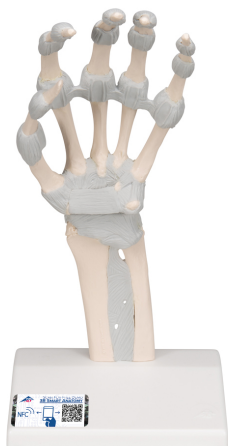

Hand Skeleton Model with Elastic Ligaments - 3B Smart Anatomy

Item No. 1013683 [M36]
Weight 0.24 kg
Dimensions 14 x 10 x 28 cm
Brand 3B Scientific

[Read More](#)

SKU:

Categories: Arm and Hand Skeleton Models



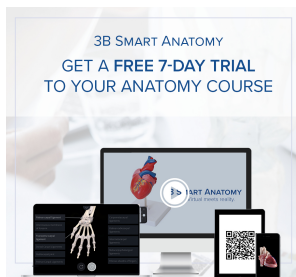

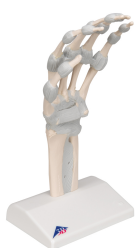

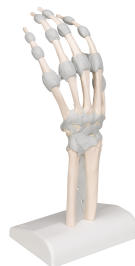

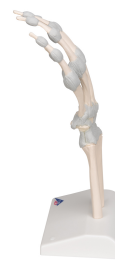

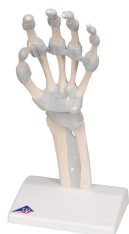

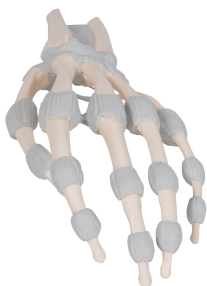

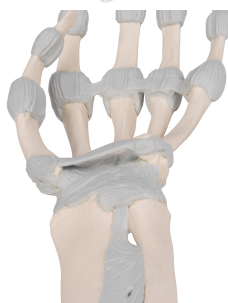

Product Description

New **anatomy app** called 3B Smart Anatomy now included for FREE with Hand Skeleton Model with Elastic Ligaments.

Every original 3B Scientific anatomy model now includes these additional **FREE features**:

- Free access to the **anatomy course** 3B Smart Anatomy, hosted inside the award-winning Complete Anatomy app by 3D4Medical
- The 3B Smart Anatomy course includes **23 digital anatomy lectures**, 117 different virtual anatomy models and 39 anatomy quizzes to test your knowledge
- Bonus: **FREE warranty upgrade from 3 to 5 years** with every product registration

TIP: You will also receive access to a **free 3-day trial to all premium features** of the Complete Anatomy app when you sign up for your 3B Smart Anatomy course.

To unlock these benefits, simply scan the label located on your model and register online. All 3B Smart Anatomy features are **completely free of charge** for you. [Click here](#) to learn more.

This single-part hand skeleton model shows the anatomy of the ligaments in the hand in detail. It is ideally suited both as a teaching aid as well as for anatomy classes, such as for medical students, physiotherapists and occupational therapists. The carpals (ossa carpi), the metacarpals (ossa metacarpi) and finger bones (ossa digitorum manus) are shown as osseous structures. In the distal area of the forearm, the radius and the ulna are represented.

- The fibrous layer of connective tissue, described in anatomy as the membrana interossea, is shown. It extends between both of these long bones.
- The retinaculum flexorum, which forms the top of the carpal tunnel, an anatomical area of clinical relevance, is also shown.
- All ligaments, the membrana interossea and the retinaculum flexorum are shown flexibly so that functional movements can be simulated for teaching purposes, in particular the joints in the wrist.

3B Smart Anatomy explained in 90 seconds: