



SEM TRAINERS & SYSTEMS

WHERE TIME MOVES AHEAD TO KEEP PACE WITH KNOWLEDGE

SEM- Scientific Educative Methods in Science, Engineering & Medicine

Mobile : +91 88495 63724
Mobile 1: +91 98791 03905

Email: sem@semtrainers.com
Website: www.semtrainers.com



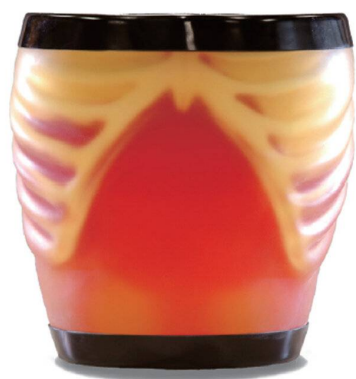

Ultrasound Examination Training Phantom"ABDFAN"

Item No. US-1B
Weight 20 kg
Brand KYOTO KAGAKU, JAPAN

[Read More](#)

SKU:

Categories:Ultrasound Phantom



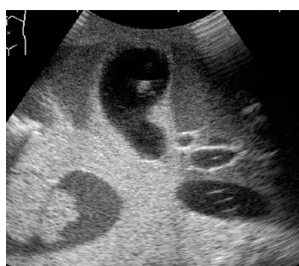

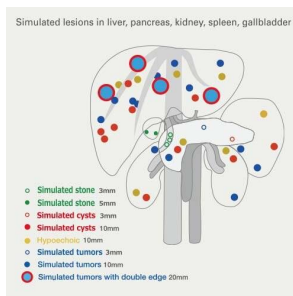

Product Description

Abdominal ultrasound phantom with pathologies

Features

1. Detailed hepatobiliary, pancreatic and other abdominal anatomy
2. Eight Couinaud's hepatic segments can be localized
3. ABDFAN has various simulated lesions to provide wider training variety

Training skills / Applications

Set includes

Size (approx.)

Packing size (approx.)

Weight (approx.)

Packing weight (approx.)

Materials

Related products

Production ? Development Supervision

Anatomy

Pathologies

Update

Basics of abdominal sonography:-Cross sections and sonographic anatomy Sonographic demonstration of each individual organ Localization of hepatic Couinaud's segments
41900-100 full set : 1 ultrasound phantom "ABDFAN" / 1 anatomical model "ECHO-ZOU" / 1 positioning pillow / 1 talcum powder/ 1 tutorial manual (DVD) /1 storage case / 1 instruction manual 41900-030 : 1 ultrasound phantom "ABDFAN" / 1 positioning pillow /1 talcum powder/ 1 tutorial manual (DVD) /1 storage case / 1 instruction manual
W29 x D19 x H31cm / W11.4 x D7 x H12.2in
41999-100: W72 x D44 x H39cm / W28 x D17 x H15in 41900-030: W44 x D39 x H42cm / W17.3 x D15.3 x 16.5in
12kg/26.5lbs
20kg / 44lbs
Polyurethane elastomer / Latex free
US-1 Ultrasound Examination Training Phantom "ECHOZY" MW43"AbdoAbby" Abdominal Examination Simulator US-5 FAST/Acute Abdomen Phantom "FAST/ER FAN"
Junji Machi, MD,PhD University of Hawaii at Manoa and Kuakini Medical Center
Liver (segmental anatomy, portal and hepatic venous systems, ligamentu, teres and ligamentum venosum) Biliary tract (gallbladder, cystic duct, intrahepatic and extrahepatic bile ducts) Spleen / kidneys Detailed vascular structures (aorta, vena cava, celiac artery and its branches, portal vein and its branches, superior mesenteric vessels, renal vessels, and more)
Hepatic lesions (cystic and solid) / Gallbladder and bile duct stones / Pancreatic tumors (one invading the portal vein) / Splenic lesions / Both kidney lesions / Left adrenal tumor
August 27, 2020